The Protective Effect of Melatonin against Lead Acetate toxicity

Dalia D. Abd El-Monem and Mona Ahmed Foaad

Zoology Dept, Girls Collage for Arts, Science and Education, Ain Shams Univ. Egypt dalia dem@hotmail.com

Abstract: The present study was designated to evaluate the protective effect of melatonin (MLT) against lead acetate (LA) toxicity through comet assay and histological studies. Male mice were used in this experiment; animals were divided into 6 groups of 4 animals each. First group received orally solvent (4% ethanol) and served as control and the other groups received orally MLT (10mg/kg b.wt) and/or 50, 100 mg/kg body weight of lead acetate for 21 days. Mice were scarified 24 hrs after the last treatment. The results indicated that MLT alone did not induce any significant changes in the DNA tail moment values of liver cells as compared with control. Also MLT showed normal histological picture of liver and kidney. In contrast, LA treated mice showed significant increases in the tail moment values of the liver cells. In addition, LA treated mice exhibited degenerated hepatocytes and portal inflammatory cell infiltrations. Also, the kidneys showed degenerated glomeruli, severe congestion and haemorrhages. Meanwhile, Co-administration of MLT with LA weakened the severity of DNA lesion in liver and the pathological changes in kidney and liver of LA treated mice. These results pointed out the protective effect of MLT against the toxicity of lead acetate.

[Dalia D. Abd El-Monem and Mona Ahmed Foaad. **The Protective Effect of Melatonin against Lead Acetate toxicity.** Journal of American Science 2012; 8(3): 478-485]. (ISSN: 1545-1003). <u>http://www.americanscience.org</u>. 64

Key words: lead acetate, melatonin, comet assay, histological changes, liver, kidney, mice.

1. Introduction

Lead acetate (LA) is used in dyeing and printing cotton, in varnishes, chrome pigments, the manufacture of pesticides, antifouling paints, analytical reagents, hair dyes and as an astringent and water repellent (Johonson, 1998). Several *in vitro* and *in vivo* studies have shown that different LA metabolic pathways result in reactive oxygen species generation and alteration of antioxidant defense systems (Hsu *et al.*, 1997; Aykin-Burns *et al.*, 2005 and Xu *et al.*, 2008). Haleagrahara *et al.* (2011) reported that exposure to lead acetate caused a marked increase in lipid peroxidation and a reduction in free radical scavenging enzymes in bone marrow.

In addition, lead and its conjugated compounds are known genotoxic agents affecting the integrity of chromosomes. Several studies indicated the genotoxic effect of LA, by means of chromosomal aberrations (Nehéz et al., 2000), micronucleus test (Çavaş, 2008) and sister chromatide exchange (Tapisso et al., 2009). Also, LA induced DNA damage in lung and liver of CD-1 rats (Valverde et al., 2002); in lymphocytes of humans (Woźniak and Blasiak 2003) and mice (XU et al., 2008); in rat germinal cells (Nava-Hernández et al., 2009). Additionally, <u>Woźniak and Blasiak</u> (2003) suggested that LA may induce single-strand breaks and double-strand breaks in DNA as well as DNA-protein cross-links

Moreover, lead is listed as a human carcinogen on the basis of rodent tests (ARC, <u>1994</u>).

Liver plays a major role in lead's metabolism, which makes it in special risk due to the oxidative action yielding from lead metabolism. **Sivaprasad** *et al.* (2004) revealed that, lead-induced lipid peroxidation of cellular membranes, which plays a crucial role in the mechanisms of its hepatotoxic action. Additionally, lead is known to also affect the kidney, which is another important target (Garçon *et al.*, 2007). Lead produces oxidative damage in the kidney as evidenced by enhancing lipid peroxidation (Farrag *et al.*, 2007; El-Nekeety *et al.*, 2009).

On the other hand, melatonin which is the endogenous molecule produced in the human and vertebrate pineal gland in darkness (Challet, 2007), possesses immunomodulative, anti-inflammatory and antioxidant properties. MLT was reported to reduce the amount of membrane lipid peroxidation products and DNA damage (Reiter *et al.*, 2003, Konturek *et al.*, 2007). Moreover, MLT has been proven to be more potent antioxidant than vitamin E and vitamin A (Korkmaz *et al.*, 2009). Thus, for its antioxidant potential MLT has been proposed to use for the protection against molecular damage by oxygen and nitrogen-based toxic reactants (Reiter *et al.*, 2004).

This study aimed to assess the protective effect of melatonin against the genotoxicity of lead acetate using DNA comet assay in liver and determination of histological changes in both liver and kidney.

2. Material and Methods

A- Animals and treatments

The present study was carried out using 24 adult male mice 9-12 months' age and 25-30 g in weight which were purchased from the animal house of The National Research Center, Cairo, Egypt. Animals were kept in groups of 4 in different cages, and acclimatized for 7 days before dosing. Standard laboratory chow and fresh tap water were provided *ad libitum*. Mice were divided into 6 groups of 4 animals each. Animals in the first group were given the solvent (4% ethanol) via oral gavage and served as control. Mice in the other groups received oral gavage of 10mg/kg b.w melatonin (**Vijayalaxmi** *et al.*, **1999**) and or 50 and 100mg/kg b.w lead acetate for 21 days. Mice were sacrificed 24hrs after the last treatment. After sacrificing, Animals were rapidly dissected and the liver was cleaned and small pieces were left in -4° C for comet assay. Other samples (liver and kidney) were immediately fixed in 10% formalin solution for histological studies.

B- Chemicals

Lead acetate and Melatonin (5-Methoxy-Nacetyltryptamine) were purchased from Sigma-Aldrich. Melatonin solution was made by dissolving 1 mg in 4% ethanol. Normal melting agarose, low melting agarose, triton X-100, sodium N-lauryl sarcosine, ethylenediamine tetraacetic acid, trishydroxymethyl aminomethane, ethidium bromide, Giemsa, and other common chemicals were purchased from Sigma-Aldrich.

D- Comet assay

The alkaline single-cell gel electrophoresis was performed by the method of Sasaki et al. (1997). The liver was minced and suspended in 4 mL of chilled homogenizing solution (0.075 M NaCl and 0.024 M Na₂EDTA, pH 7.5), then homogenized gently at 500 to 800 rpm on ice. To obtain nuclei, the homogenate was centrifuged at 700g for 10 min, and the pellet was gently resuspended in 4.0 ml of chilled homogenizing buffer. After that, 75 μ l of a mixture containing equal volumes of sample (nuclei preparation) and low melting agarose (2% in phosphate buffer saline) was quickly layered on 1% normal melting point agarose (NMA) (prepared in distilled water) precoated and overnight dried slides and covered with a coverslip. Then the slides were placed on a chilled plate to allow complete polymerization of agarose. Finally 75 µl of 0.5% NMA in PBS was quickly layered in the same manner after removing the coverslip and allowed to solidify on chilled plate. Slides were then immersed in the lysis buffer (containing 2.5 M NaCl, 100 mM EDTA, 10 mM Tris, 1% sarcosine, pH 10.0 adjusted with 10 N NaOH and with 5% DMSO and 1% Triton X-100 was added just before use) for 1 hr at 48°C in the dark. After lysis, the slides were transferred on a horizontal electrophoresis platform and immersed in electrophoresis buffer (300 mM sodium hydroxide and 1 mM EDTA, pH > 13.0) for 20 min for unwinding of DNA. Electrophoresis was performed for 15 min at constant voltage (1 V/cm and 300 mA). After electrophoresis, the slides were washed thrice with neutralizing buffer (0.4 M Tris-HCl, pH 7.4) for 5 min each. Slides were dehydrated in absolute methanol for 10 min and left at room temperature to dry. The whole procedure was performed in dim light or dark to minimize artefactual DNA damage. Just before visualization, each slide was stained with 50 μ l of ethidium bromide (20 μ l/ml), rinsed with water, and covered with a coverslip. The slides were examined at 200x magnification using Olympus fluorescent microscope. All slides were coded and examined blindly. A total of 100 randomly selected cells from two replicate slides (50 cells per slide) were examined per sample. The analysis of comet cells was done using TriTek Comet Score Freeware v1.5.

The tail moment (a measure of tail length X a measure of DNA in the tail) was taken as the measurement of DNA damage (Olive *et al.*, 1990).

Histological studies:

Liver and kidney samples from mice were carefully dissected and fixed in 10% buffered formalin, then dehydrated through graded series of alcohol and embedded in paraffin. Sections (5μ m) were cut and stained with Haematoxylin and Eosin (**Drury and Wallington, 1980**). The stained sections were examined and photographed under a light microscope.

F- Statistical analysis

Results of the different treatment groups were compared to data obtained from untreated mice using Students'*t*-test (Fowler *et al.*,1998). Significance was indicated by P values <0.05.

3-Results and Discussion

The SCGE assay is a rapid and sensitive procedure for quantitating DNA lesions in mammalian cells (Fairbairn et al., 1995). In the present investigation, no significant induction of comets having well separated heads and tails were observed in melatonin treated group (Table1).In contrary, the alkaline comet assay revealed significant dose dependent increases in the tail moment values of LA treated groups as compared to controls (Table 1; Figure 1). This result is compatible with the findings of Woźniak and Blasiak, 2003; Arif et al., 2008 and Xu et al., 2008. Additionally, Valverde et al., 2002 declared that lead acetate inhalation induces systemic DNA damage in liver cells which make it a target organ of this metal. However, MLT Co-treatment significantly reduced the tail moment values from (9.04±1.3) after LA treatment (50mg/kg) to (2.66 ± 3.12) . These results are in agreement with Sliwinski et al. (2007).

Histological changes in animal liver tissue provide a rapid method to detect effects of irritants, not only in liver but in various tissues and organs (**Bernet** *et al.*, 1999). In the present investigation, examination of H&E liver sections of both control and MLT groups

revealed that the parenchyma was formed of classic hepatic lobules having the central veins in their middle from the central veins branching and anastomosing cords of hepatocytes radiate. The hepatocytes appeared polyhydral in shape, with mildly vacuolated cytoplasm and rounded vesicular nuclei, some hepatocytes appeared binucleated, blood sinusoid were situated between cords of hepatocytes and lined by flattened endothelial cells and VonKupffer cells. Additionally, examination of kidney sections revealed normal cellular architecture with distinct kidney cell. However, examined liver sections of mice treated with LA after three weeks showed vacuolar, hydropic and fatty changes (Fig.2) as well as congestion and mononuclear inflammatory (Fig. 3). Some sections showed cells necrosis changes (Fig.4). Finally, the portal areas showed congestion (Fig. 5), mild fibrosis and degeneration (Fig.6). Similar results were reported by Shalan et al. (2005); Badiei et al. (2006) and Khan et al. (2008). Moreover, LA induced marked glomerular, tubular and interstitiail alterations in the kidneys treated groups, such as: hypercellularity, proliferation and glomerular basement membrane thickening (Fig. 7), congestion associated with the inter-tubular blood capillaries dilation (Fig. 8), necrotic proximal tubules (Fig. 9), increased periglomerular space (Fig. 10), severe congestion and haemorrhages, degeneration (Fig.11), these observation are in agreement with Siddiqui et al. (2002).

Oxidative stress can arise when the production of ROS exceeds the antioxidant capacity of the cell, resulting in damage to membrane lipids, cellular DNA, and cells proteins (Ames et al., 1993; Conklin, 2000). In the present investigation, the DNA damage induced after LA administration could be attributed to the excessive generation of highly ROS (Hsu et al., 1997; Aykin-Burns et al., 2005 and Xu et al., 2008) and lipid peroxidation due to the metabolic pathways of LA 2011) which has been (Haleagrahara et al., considered as one of the direct mechanisms underlying lead-mediated DNA damage (Acharva et al., 2003). Additionally, Monterio et al., 1995 suggested that lead-induced oxidative stress by disrupting the delicate prooxidant/antioxidant balance that exists within mammalian cells.

Moreover, alteration of the morphological structure of liver and kidney tissues of LA treated groups may be due to the oxidative damage occurred in the cellular membranes by the accumulation of LA oxidant metabolites, and by direct or indirect inhibition of antioxidant enzymes, reducing the total antioxidant protection of the cell, which affecting membrane structure and function and altering the physiological processes of these organs and tissues (**Rendón-Ramirez** *et al.*, 2007). These damages which are reflected in cellular structural, morphological and molecular changes which appeared in this investigation are in accordance with the observation of **Rendón-Ramirez** *et al.*, 2007; Suradkar *et al.*, 2010; Ponce-Canchihuamán *et al.*, 2011.

On the other hand, the powerful antioxidant capacity of melatonin which appeared in the present investigation in the form of reduction in DNA damage and histological recovery of liver and kidney may be attributed to its potential to eliminate free radicals by the donation of electrons (Hardeland, 2005) For example, melatonin may neutralize hydroxyl radicals released after LA metabolization by forming 3hydroxymelatonin, which is excreted in the urine (Tan et al., 1998). MLT may also interact with oxygen and nitrogen-based toxic reactants (Reiter et al., 2004). Additionally, Metabolites of melatonin, including the major hepatic metabolite 6-hydroxymelatonin, as well as N-acetyl-N-formyl-5-methoxykynuramine and Nacetyl- 5-methoxykynuramine have been shown to detoxify radicals themselves (Tan et al., 2007). In addition to these direct interactions with ROS, melatonin may induce upregulation of the activity of antioxidants and antioxidant enzymes, it appears to increase the activity and/or expression of hepatic antioxidant enzymes, such as superoxide dismutase (SOD), glutathione (GSH), glutathione peroxidase (Gpx) and glutathione reductase (GSR), in the environment of oxidative stress (El-Missiry, 2000; Meki and Hussein, 2001; Rodriguez et al., 2004; Tomás-Zapico and Coto-Montes, 2005), which in repair of lesions in cellular DNA involved (Vijayalaxmi et al., 2004). MLT also has the ability to attenuate hepatic LPO (Jung et al., 2009). Moreover, Sliwinski et al., 2007 reported the protective effect of MLT against oxidative DNA damage by chemical inactivation of a DNA-damaging agent as well as by stimulating DNA repair. In conclusion, melatonin remarkably reduced DNA damage induced by LA as well as, recovery of liver and kidney tissues and this ameliorative action of MLT could be attributed to its powerful antioxidant activity.

Corresponding author

Dalia D. Abd El-Monem Zoology Dept, Girls Collage for Arts, Science and Education, Ain Shams Univ. Egypt dalia_dem@hotmail.com

Table 1: Means of tail moment in	liver cells of mice post-	treatment with lead acetate an	d/or melatonin.

	control	melatonin	Lead acetate		Melatonin + Lead acetate	
Treatment Tail moment	4% ethanol	10 mg/kg	50mg/kg bw	100 mg/kg bw	10 mg/kg MLT 50mg/kg bw LA	10 mg/kg MLT 50mg/kg bw LA
mean	1.11	1.37	9.04	10.4	2.66	8.97
± S.D.	0.54	1.03	1.30	4.255	3.12	6.62
t-test (P-values)	-	0.67	0.0001	0.0049	0.009	0.73

MLT = melatonin LA = lead acetate

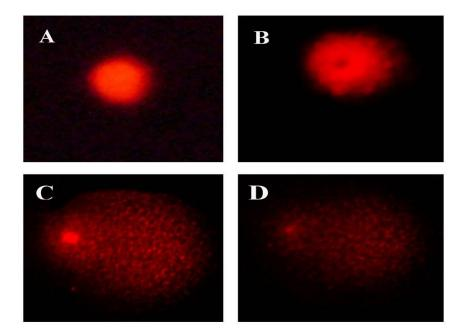

Fig. 1: Various degrees of DNA damage induced after lead acetate and/or melatonin treatment from (A) undamaged cell; (B) slightly damaged cell to (C&D) highly damaged cells.

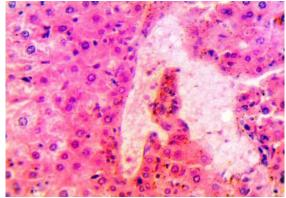

2: examined liver sections of mice treated Fig.3: liver section showing congestion and Fig. with LA after three weeks showed vacuolar, hydropic and fatty changes (HX&E)x400

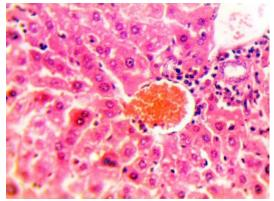

mononuclear inflammatory. (HX&E)x400

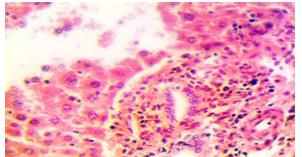

Fig. 4: liver section showing necrosis changes (HX&E)x400

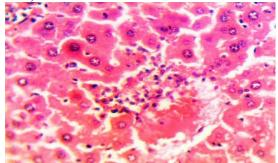

Fig.6: liver section showing mild fibrosis and degeneration (HX&E)x400

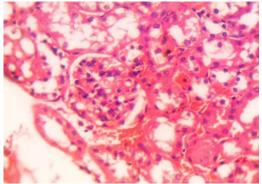

Fig. 8: kidney section showing congestion associated Fig. 9: kidney section showing necrotic proximal with the inter-tubular blood capillaries dilation (HX&E)x400

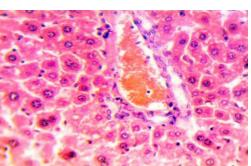

Fig. 5: liver section showing in congestion the portal area (HX&E)x400

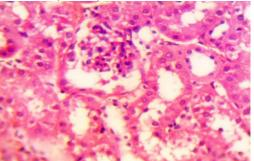

Fig. 7: kidney section showing hypercellularity, proliferation and glomerular basement membrane thickening (HX&E)x400

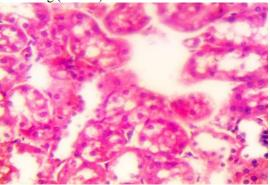

tubules (HX&E)x400

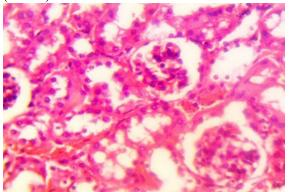

10: kidney section showing increased Fig. periglomerular space (HX&E)x400

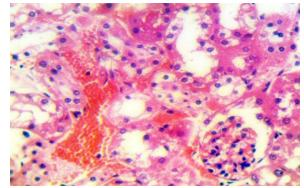

Fig. 11: kidney section showing severe congestion and haemorrhages, degeneration (HX&E)x400

References

- Acharya, U.R.; Acharya, S. And Mishra, M. (2003): Lead acetate induced cytotoxicity in male germinal cells of Swiss mice. Ind Health.;41(3):291-4.
- Ames, B.N.; Shigenaga, M.K. and Hagen, T.M. (1993): Oxidants, antioxidants, and the degenerative diseases of aging. Proc. Natl. Acad. Sci. U. S. A., 90:7915-7922.
- ARC (Seventh Annual report on carcinogens) (1994): National toxicology program. National Institute of environmental Health Sciences. Research Triangle Park, North Carolina.
- Arif, M.; Kabir, Y.; Hassan, F.; Zaved Waise1, T.M.; Ehsanul Hoque, M. d. and Rahman, S. (2008): Increased DNA damage in blood cells of rat treated with lead as assessed by comet assay Bangladesh J Pharmacol., 3: 97-101.
- Aykin-Burns, N.; Franklin, E. A. and Ercal, N. (2005): Effects of N-acetylcysteine on lead-exposed PC-12 cells. Arch Environ Contam Toxicol., 49(1):119-23.
- Aykin-Burns, N.; Franklin, E. A. And Ercal, N.(2005): Effects of N-acetylcysteine on leadexposed PC-12 cells. Arch Environ Contam Toxicol., 49(1):119-23.
- Badiei, K.; Mostaghni, A.; Nowrooziasl, A. and Tabatabael, N. (2006): Ameliorate effects of Allium sativum on subclinical lead toxicity in goats. Pak Vet J., 26(4): 184–6.
- Bernet, D.; Schmidt, H.; Meier, W.; Burkhardt-holm, P. and Wahli, T. (1999): Histopathology in Fish: proposal for a protocol to assess aquatic pollution. J. Fish Dis., 22: 25-34.
- Çavas, T. (2008): *In vivo* genotoxicity of mercury chloride and leadacetate: micronucleus test on acridine orange stained fish cells Food Chem Toxicol., 46: 352–358.
- Challet, E. (2007): "Minireview: Entrainment of the Suprachiasmatic Clockwork in Diurnal and Nocturnal Mammals". Endocrinol.,148 (12): 5648– 55.
- Conklin, K. A. (2000): Dietary antioxidants during cancer chemotherapy: impact on chemotherapeutic effectiveness and development of side effects. Nutr Cancer; 37(1):1-18.
- Drury, R. and Wallington, E. (1980): Carleton's Histological Techinques. 5th ed .Oxford University Press. London NY. Toronto 119-200.
- El-Missiry, M. A. (2000): Prophylactic effect of melatonin on lead induced inhibition of heme biosynthesis and deterioration of antioxidant systems in male rats. J Biochem Mol Toxicol., 14: 57-62.
- El-Nekeety, A. A.; El-Kady, A. A.; Soliman, M. S.; Hassan, N.S. and Abdel-Wahhab, M. A. (2009): Protective effect of Aquilegia vulgaris (L.) against

lead acetate-induced oxidative stress in rats. Food Chem Toxicol., 47:2209–15.

- Fairbairn, D.W.; Olive, P.L. and O'Neill K.L. (1995): The comet assay: a comprehensive review Mutat. Res., 339: 37–59.
- Farrag, A. R.; Mahdy, K. A.; Abdel Rahman, G. H. and Osfor, M. M. (2007): Protective effect of Nigella sativa seeds against lead-induced hepatorenal damage in male rats. Pak J Biol Sci., 10:2809–16.
- Fowler, J.; Cohen, L. and Jarvis, P. (1998): Practical statistics for field biology. 2nd ed. John Wiley & Sons, Chichester, New York.
- Garçon, G.; Leleu, B.; Marez, T.; Zerimech, F.; Haguenoer, J. M.; Furon, D. and Shirali, P. (2007): Biomonitoring of the adverse effects induced by the chronic exposure to lead and cadmium on kidney function: usefulness of alpha-glutathione Stransferase. Sci Total Environ., 377:165–72.
- Haleagrahara, N.;Jackie, T.; Chakravarthi, S. And Kulur, A. B. (2011): Protective Effect of Alphalipoic Acid Against Lead Acetate-Induced Oxidative Stress in the Bone Marrow of Rats. Intern.l J. Pharmacol., 7(2):217-227.
- Hardeland, R. (2005): Antioxidative protection by melatonin: multiplicity of mechanisms from radical detoxification to radical avoidance. Endocrine, 27: 119-130.
- Hsu, P.C.; Liu, M.Y.; Hsu, C.C.; Chen, L.Y. And Guo Y.L. (1997): Lead exposure causes generation of reactive oxygen species and functional impairment in rat sperm .Toxicol., 122: 133–143.
- Johonson, F.M. (1998:) The genetic effect of environmental lead. Mutat. Res., 410:123–140.
- Jung, K. H.; Hong, S. W.; Zheng, H.M.; Lee, D. H. and Hong, S. S. (2009): Melatonin down regulates nuclear erythroid 2-related factor 2 and nuclear factor-kappaB during prevention of oxidative liver injury in a dimethylnitrosamine model. J Pineal Res., 47: 173-183.
- Khan, M. S.H.; Mostafa, M. S.; Hossain, M. A. and Sayed, M. A. (2008): Effect of garlic and vita- min B-complex in lead acetate induced toxicities in mice. Bang J Vet Med., 6(2):203–10.
- Konturek, S.J.; Konturek, P.C.; Brzozowska, I.; Pawlik, M.; Śliwowski, Z.; Cześnikiewicz-Guzik, M.; Kwiecień, S.; Brzozowski, T.; Bubenik, G.A. and Pawlik, W.W. (2007): Localization and biological activities of melatonin in intact and diseased gastrointestinal tract (GIT). J. Physiol. Pharmacol., 58: 381-405.
- Korkmaz, R.J.; Reiter, T.; Topal, L.C.; Manchester, S.; Oter, D.X. And Tan (2009): Melatonin: an established antioxidant worthy of use in clinical trials. Mol. Med., 15: 43–50.
- Meki, A. R. and Hussein, A. A. (2001): Melatonin reduces oxidative stress induced by ochratoxin A in

rat liver and kidney. Comp Biochem Physiol C Toxicol Pharmacol., 130: 305-313.

- Miyamae, Y.; Yamamoto, M.; Sasaki, Y.F.; Kobayashi, H.; Igarashi-Soga, M.; Shimoi K. and Hayashi, M. (1998): Evaluation of a tissue homogenization technique that isolates nuclei for the *in vivo* single cell gel electrophoresis (comet) assay: a collaborative study by five laboratories. Mutat. Res., 418: 131-140.
- Monterio, H.; Abdalla, D.; Arcuri, A. And Bechara, E. (1995): Oxygen toxicity related to exposure to lead Clin. Chem., 31: 1673–1676.
- Nava-Hernández, M. P.; Hauad-Marroquín, L. A.; Bassol-Mayagoitia, S.; García-Arenas, G.; Mercado-Hernández, R.; Echávarri-Guzmán, M. A. and Cerda-Flores RM (2009): Lead-, cadmium-, and arsenic-induced DNA damage in rat germinal cells. DNA Cell Biol., 28(5):241-8.
- Nehéz, M.; Lorencz, R. And Desi, I. (2000): Simultaneous action of cypermethrin and two environmental pollutant metals, cadmium and lead, on bone marrow cell chromosomes of rats in subchronic administration Ecotoxicol Environ Saf., 45: 55–60.
- Olive, P. L.; Banath, J. P and Durand, R. E. (1990): Heterogeneity in radiationinduced DNA damage and repair in tumor and normal cells using the "comet" assay. Radiat Res., 122:86–94.
- Ponce-Canchihuamán, J. C.; Pérez-Méndez, O.; Hernández-Muñoz, R.; Torres-Durán, P. V. and Juárez-Oropeza, M. A. (2010): Protective effects of Spirulina maxima on hyperlipidemia and oxidativestress induced by lead acetate in the liver and kidney. Lipids Health Dis., 31:9:35.
- Reiter, R.J.; Tan ,D.X.; Gitto, E.; Sainz ,R.M.; Mayo, J.C.; Manchester, L.J.; Vijayalaxmi, L.C.; Kilic, E. And Kilic U. (2004): Pharmacological utility of melatonin in reducing oxidative cellular and molecular damage. Pol. J. Pharmacol., 56:159-170.
- Reiter, R.J.; Tan, D.X.; Mayo, J.C.; Sainz, R.M.; Leon, J. and Bandyopadhyay, D. (2003): Neurallymediated and neurally-independent beneficial actions of melatonin in the gastrointestinal tract. J. Physiol. Pharmacol., 54(4): 113-125.
- Rendón-Ramirez, A.; Cerbón-Solórzano, J.; Maldonado-Vega, M.; Quintanar-Escorza, M. A. and Calderón-Salinas, J. V. (2007): Vitamin-E reduces the oxidative damage on deltaaminolevulinic dehydratase induced by lead intoxication in rat erythrocytes. Toxicol. In Vitro, 21:1121–6.
- Rendón-Ramirez, A.; Cerbón-Solórzano, J.; Maldonado-Vega, M.; Quintanar-Escorza, M. A. and Calderón-Salinas, J. V. (2007): Vitamin-E reduces the oxidative damage on deltaaminolevulinic dehydratase induced by lead

intoxication in rat erythrocytes. Toxicol *In Vitro*, 21:1121-6.

- Rodriguez, C.; Mayo, J. C.; Sainz, R. M.; Antolín, I.;
 Herrera, F.; Martín, V. and Reiter, R. J. (2004):
 Regulation of antioxidant enzymes: a significant role for melatonin. J. Pineal Res., 36: 1-9.
- Sasaki, Y. F.; Izumiyama, F.; Nishidate, E.; Matsusaka, N. and Tisuda, S. (1997): Detection of rodent liver carcinogen genotoxicity by the single cell gel electrophoresis (comet assay) in multiple mouse organs (liver, lungs, spleen, kidney and bone marrow). Mutat Res., 391:201–214.
- Shalan, M.G.; Mostafa, M.S.; Hassouna, M.M. and El-Nabi, S.E. (2005): Amelioration of lead tox- icity on rat liver with vitamin C and Silymarin supplements. Toxicol., 206(1):1–15.
- Siddiqui, R.; Mishra, G.V. and Vohora, S.B. (2002): Effect of therapeutic doses of calcined arsenic and lead prepations in rats. Ind. J. Vet. Pathol. 26 (1 & 2): 81-82.
- Sivaprasad, R.; Nagaraj, M. and Varalakshmi, P. (2004): Combined efficacies of lipoic acid and 2,3-dimercaptosuccinic acid against lead-induced lipid peroxidation in rat liver. J. Nutr. Biochem., 15:18–23.
- Sliwinski, T.; Rozej, W.; Morawiec-Bajda, A.; Morawiec, Z.; Reiter, R. and Blasiak, J. (2007): Protective action of melatonin afanist oxidative DNA damage: chemical inactivation versus baseexcision repair. Mutat Res., 634(1-2): 220-7.
- Suradkar, S. G.; Vihol, P. D.; Patel, J. H. Ghodasara, D.J.. Joshi, B.P and Prajapati, K.S. (2010):Pathomorphological changes in tissues of Wistar rats by exposure of Lead acetate. Department of Veterinary Pathology, College of Veterinary sciences and A.H., Anand Agricultural University, Anand- Veterinary World, 3(2): 82-84.
- Tan, D. X.; Manchester, L. C.; Reiter, R. J.; Plummer, B. F.; Hardies, L. J.; Weintraub, S. T.; Vijayalaxmi and Shepherd, A. M. (1998): A novel melatonin metabolite, cyclic 3-hydroxymelatonin: a biomarker of *in vivo* hydroxyl radical generation. *Biochem Biophys Res Commun.*, 253: 614-620
- Tan, D. X.; Manchester, L. C.; Terron, M. P.; Flores, L. J. and Reiter, R. J. (2007): One molecule, many derivatives: a never-ending interaction of melatonin with reactive oxygen and nitrogen species? J. Pineal. Res., 42: 28-42.
- Tapisso, J.T.; Marques, C.C.; Mathias, M.L. And Ramalhinho, M.G. (2009): Induction of micronuclei and sister chromatid exchange in bonemarrow cells and abnormalities in sperm of Algerian mice (*Mus spretus*) exposed to cadmium, lead and zinc Mutat. Res., 678: 59–64.
- Tomás-Zapico, C. and Coto-Montes, A. (2005): A proposed mechanism to explain the stimulatory

effect of melatonin on antioxidative enzymes. J. Pineal Res., 39: 99-104

- Valverde, M.; Fortoul, T. I., Díaz-Barriga, F.; Mejía, J. and del Castillo, E. R. (2002): Genotoxicity induced in CD-1 mice by inhaled lead: differential organ response. Mutagenesis, 17(1):55-61.
- Vijayalaxmi; Meltz, M. L.; Reiter, R. J. And Herman, T. S. (1999): Melatonin and protection from genetic damage in blood and bone marrow: whole-body irradiation studies in mice. J. Pineal Res., 27(4):221-5.
- Vijayalaxmi; Reiter, R.J.; Herman, T.S. and Thomas, C.R. (2004): Melatonin as a radioprotective agent : A review. *Intern.* J. Rad. Oncol. Biol. Physics, 59(3):639-653.

2/2/2012

- Woźniak, K. and Blasiak, J. (2003): In vitro genotoxicity of lead acetate: induction of single and double DNA strand breaks and DNA-protein crosslinks. Mutat Res., 535(2):127-39.
- Woźniak, K. and Blasiak, J. (2003): *In vitro* genotoxicity of lead acetate: induction of single and double DNA strand breaks and DNA-protein cross-links. Mutat. Res., 3;535(2):127-39.
- Xu, J.; Lian, L. J.; Wu, C.; Wang, X.F.; Fu, W. Y.; Xu, L. H. (2008): Lead induces oxidative stress, DNA damage and alteration of p53, Bax and Bcl-2 expressions in mice. Food Chem. Toxicol., 46(5):1488-94.